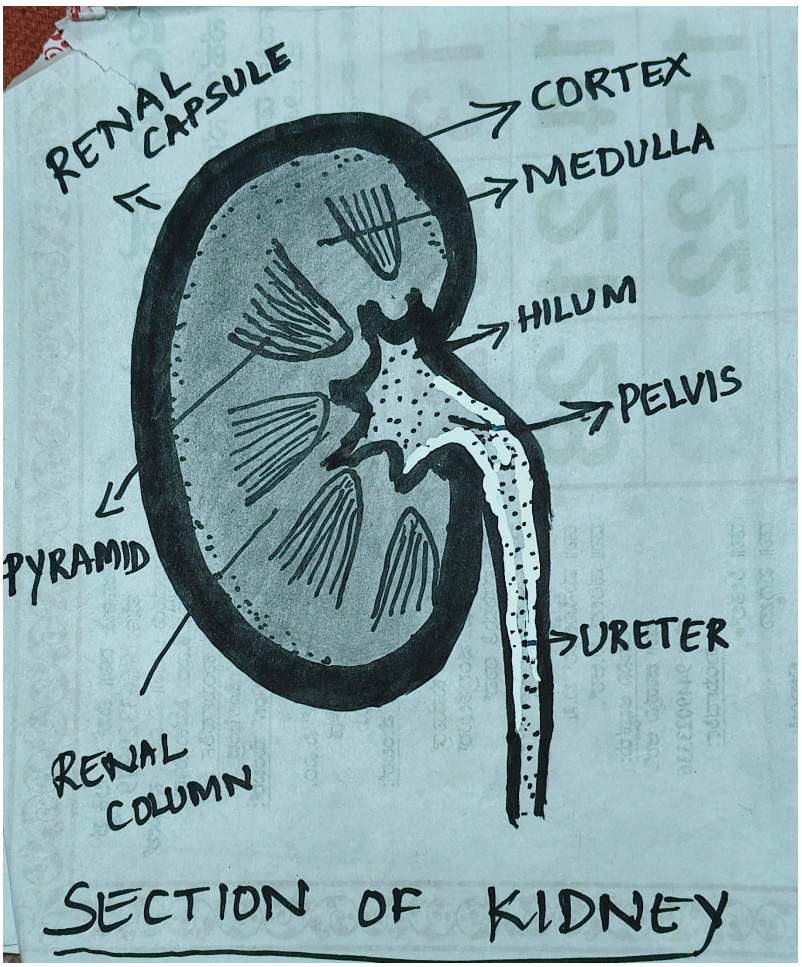
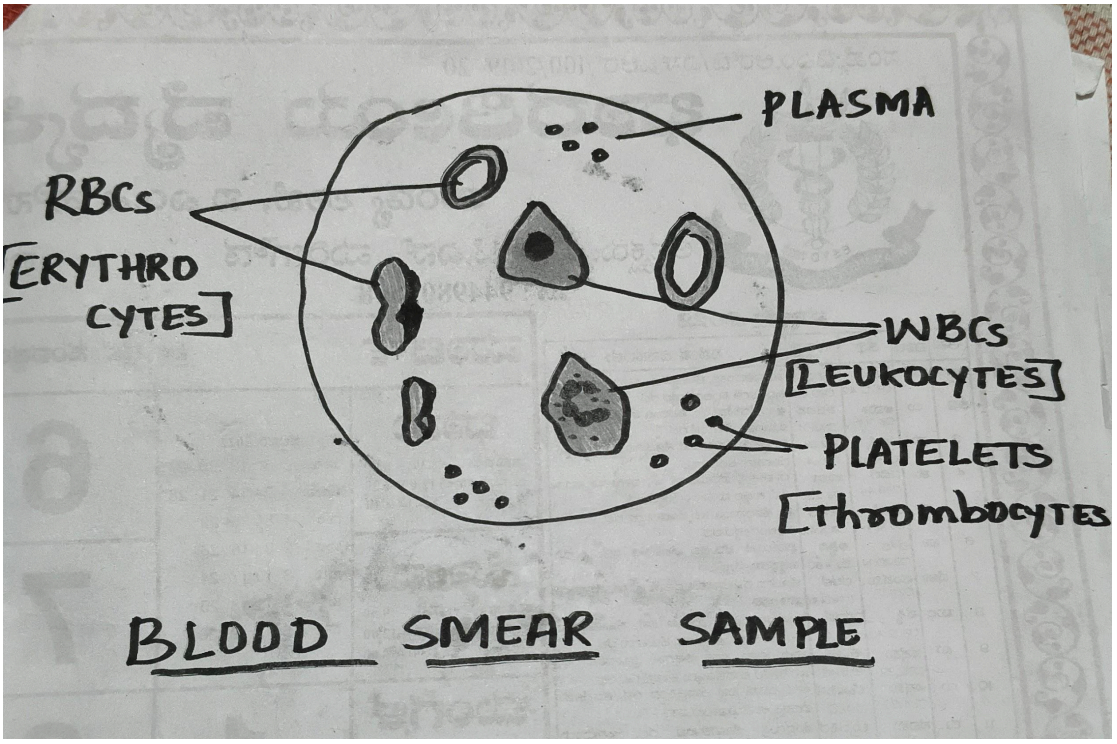
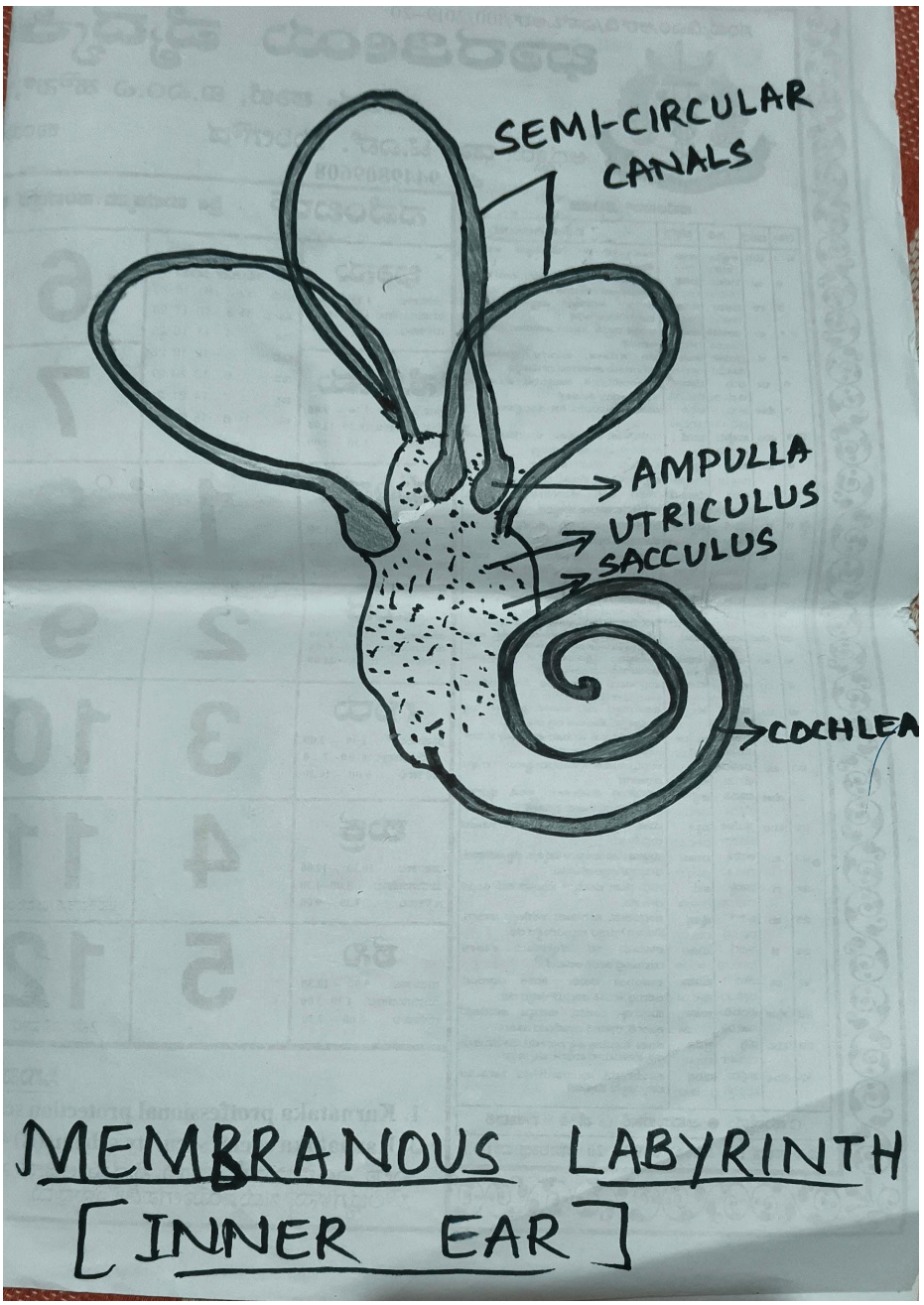


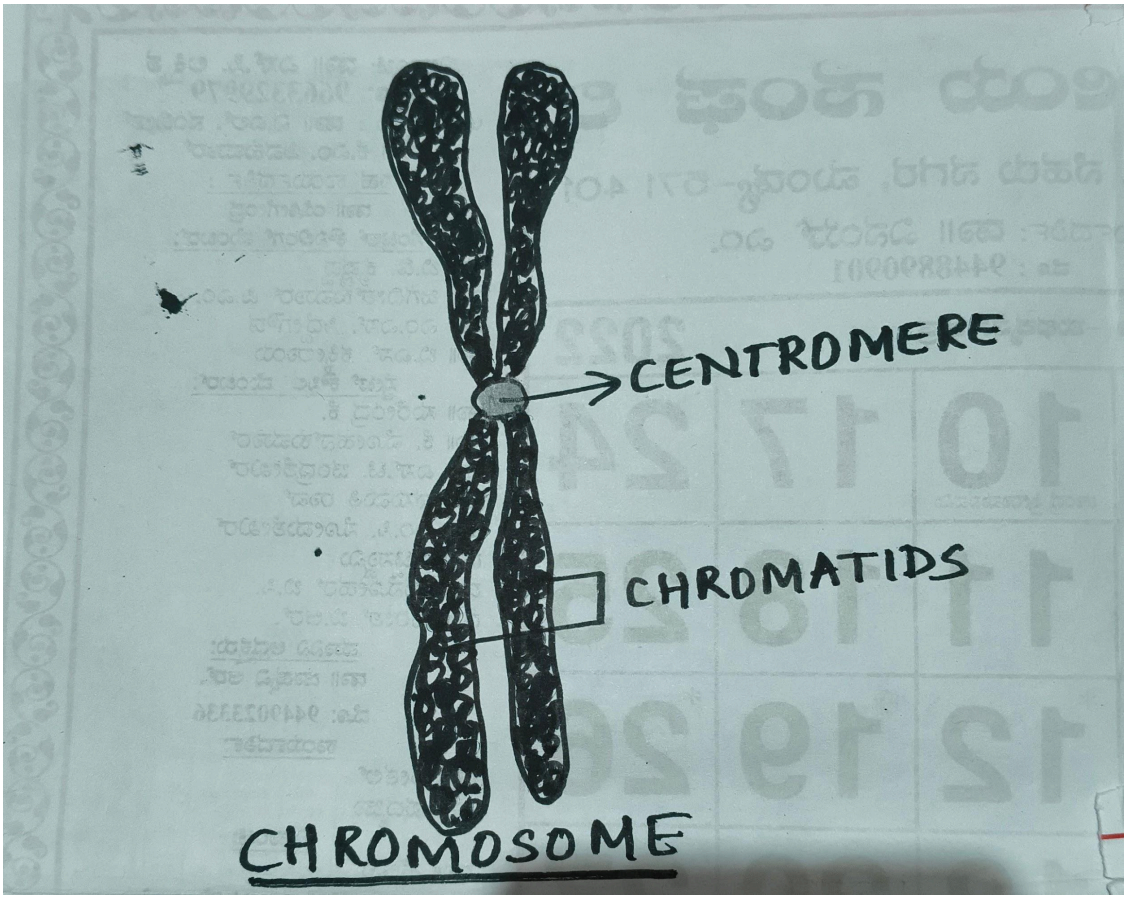
SECTION OF KIDNEY

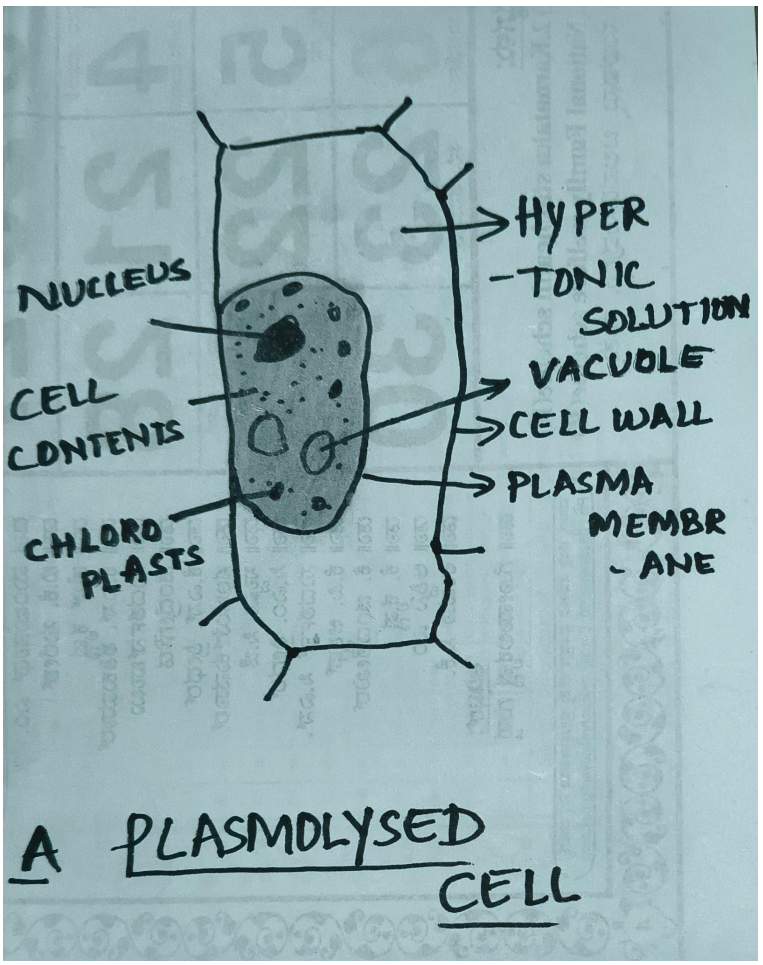


BLOOD SMEAR SAMPLE

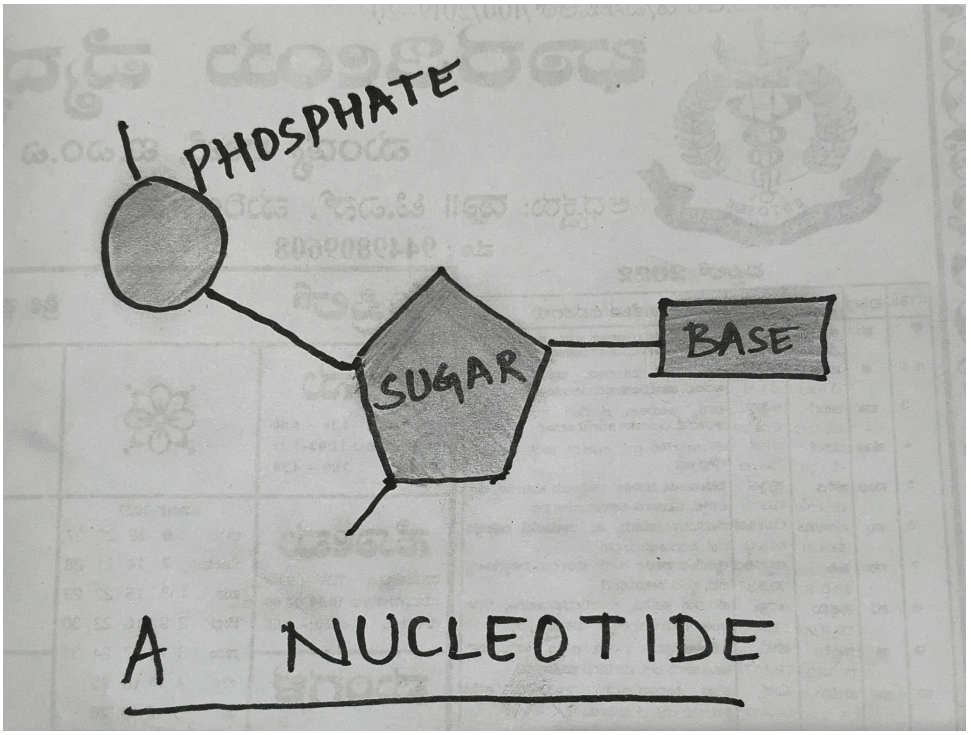


MEMBRANOUS LABYRINTH
[INNER EAR]

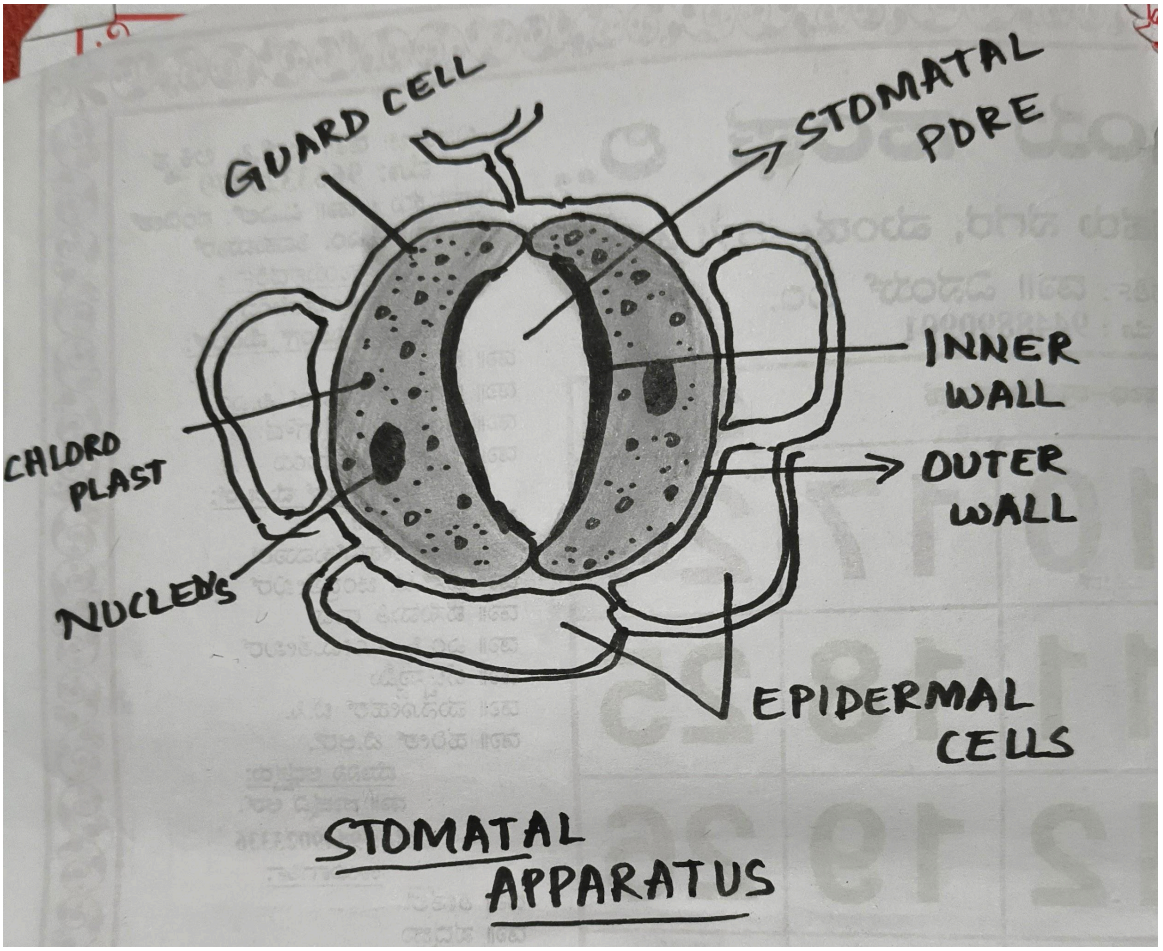

CENTROMERE
CHROMATIDS
CHROMOSOME



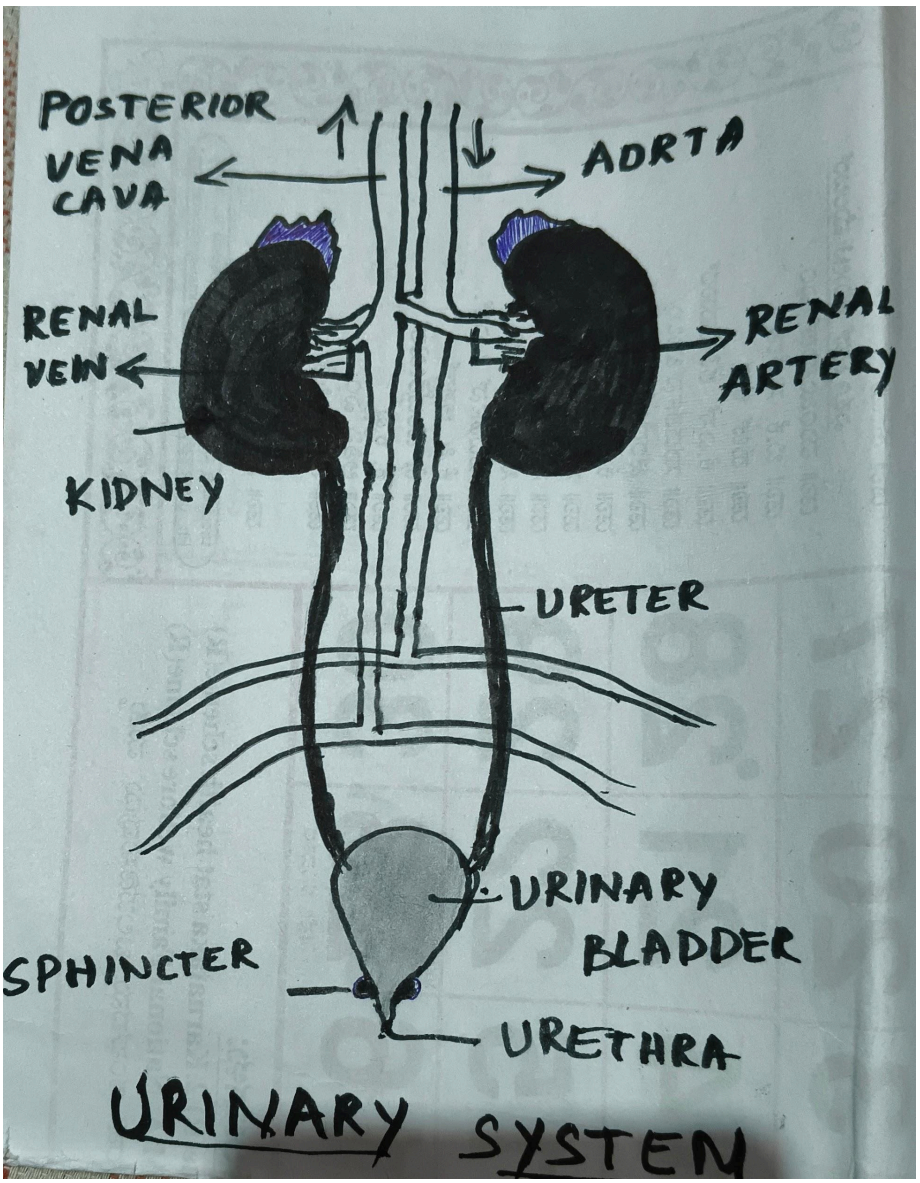
A PLASMOLYSED CELL



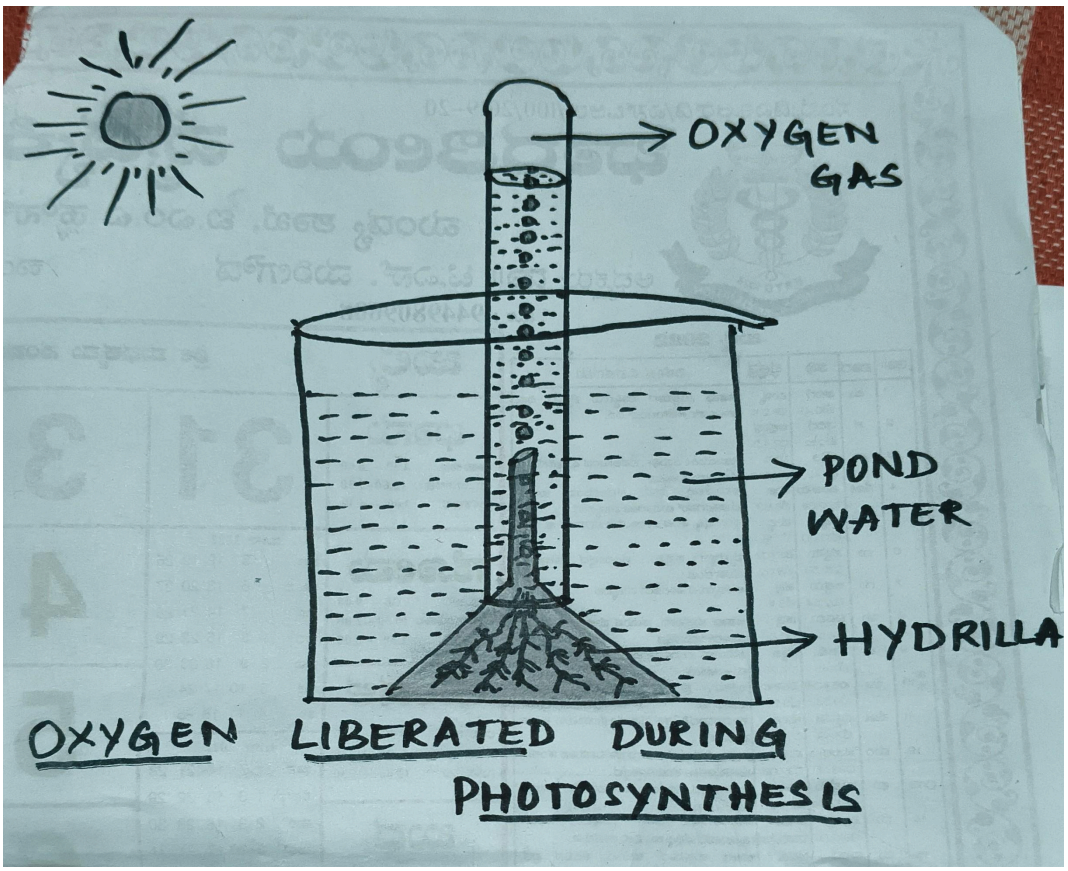
A NUCLEOTIDE

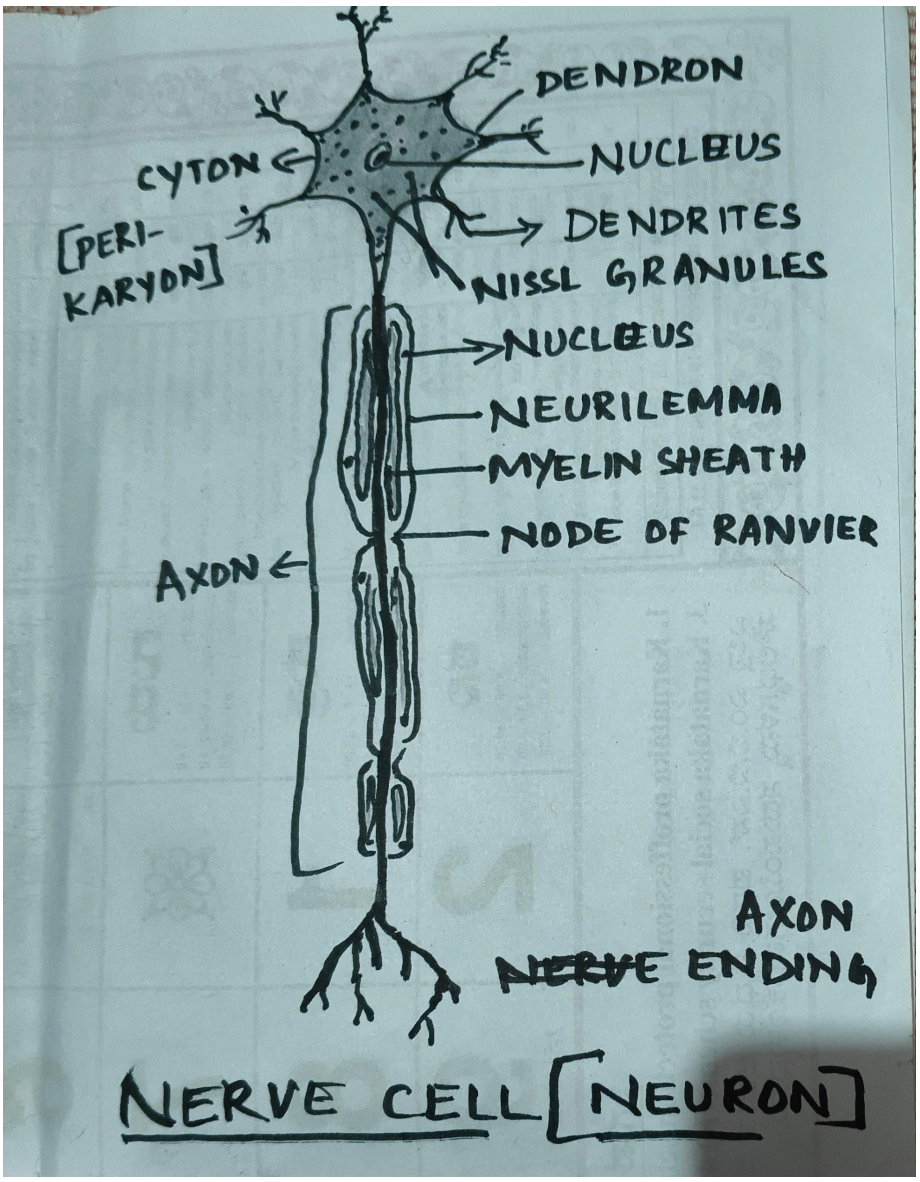


STOMATAL APPARATUS

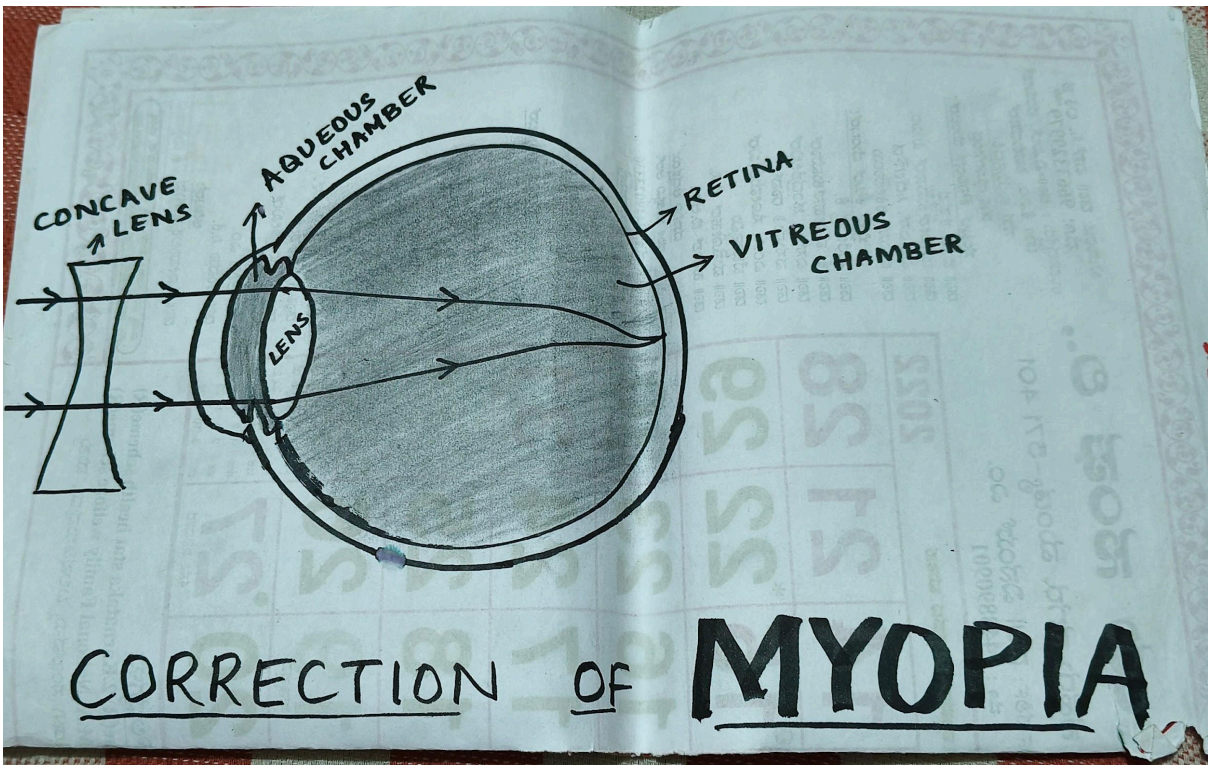


URINARY SYSTEN

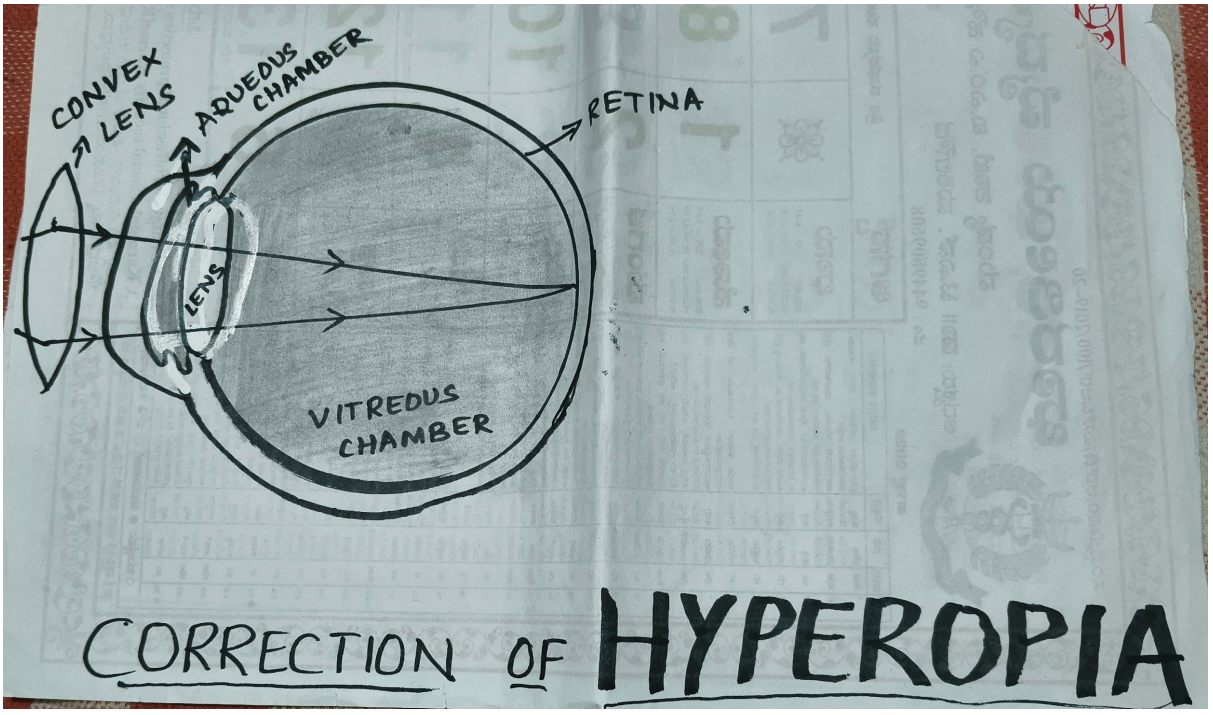

OXYGEN GAS
POND WATER
HYDRILLA
OXYGEN LIBERATED DURING PHOTOSYNTHESIS



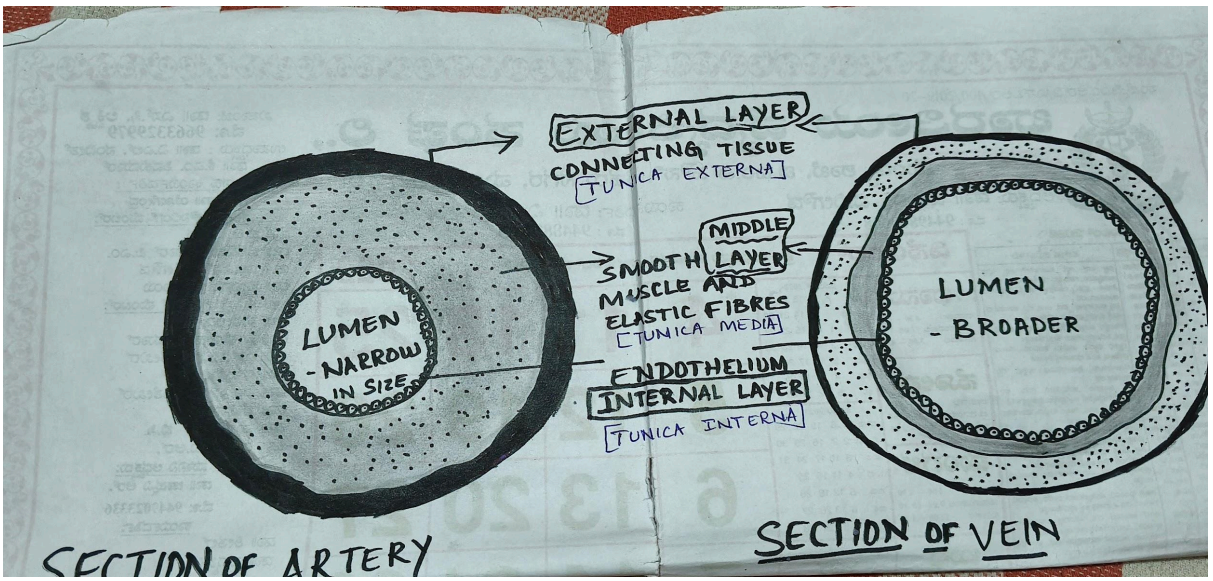
NERVE CELL [NEURON]

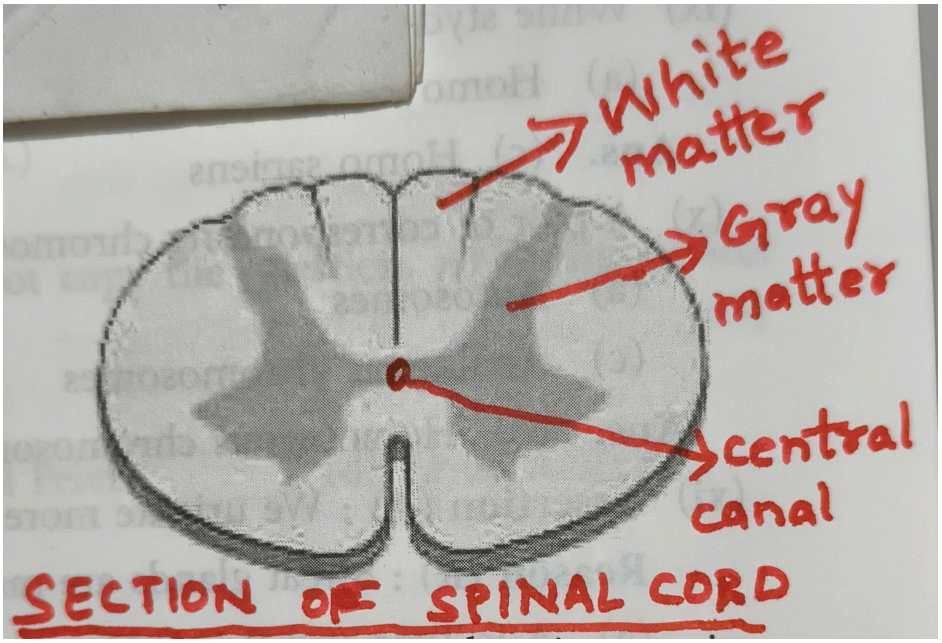


CORRECTION OF **MYOPIA**



CORRECTION OF **HYPEROPIA**


EXTERNAL LAYER
CONNECTING TISSUE
[TUNICA EXTERNA]
MIDDLE LAYER
SMOOTH MUSCLE AND ELASTIC FIBRES
[TUNICA MEDIA]
ENDOTHELIUM
INTERNAL LAYER
[TUNICA INTERNA]
LUMEN - NARROW IN SIZE
LUMEN - BROADER
SECTION OF ARTERY
SECTION OF VEIN


White matter
Gray matter
central canal
SECTION OF SPINAL CORD

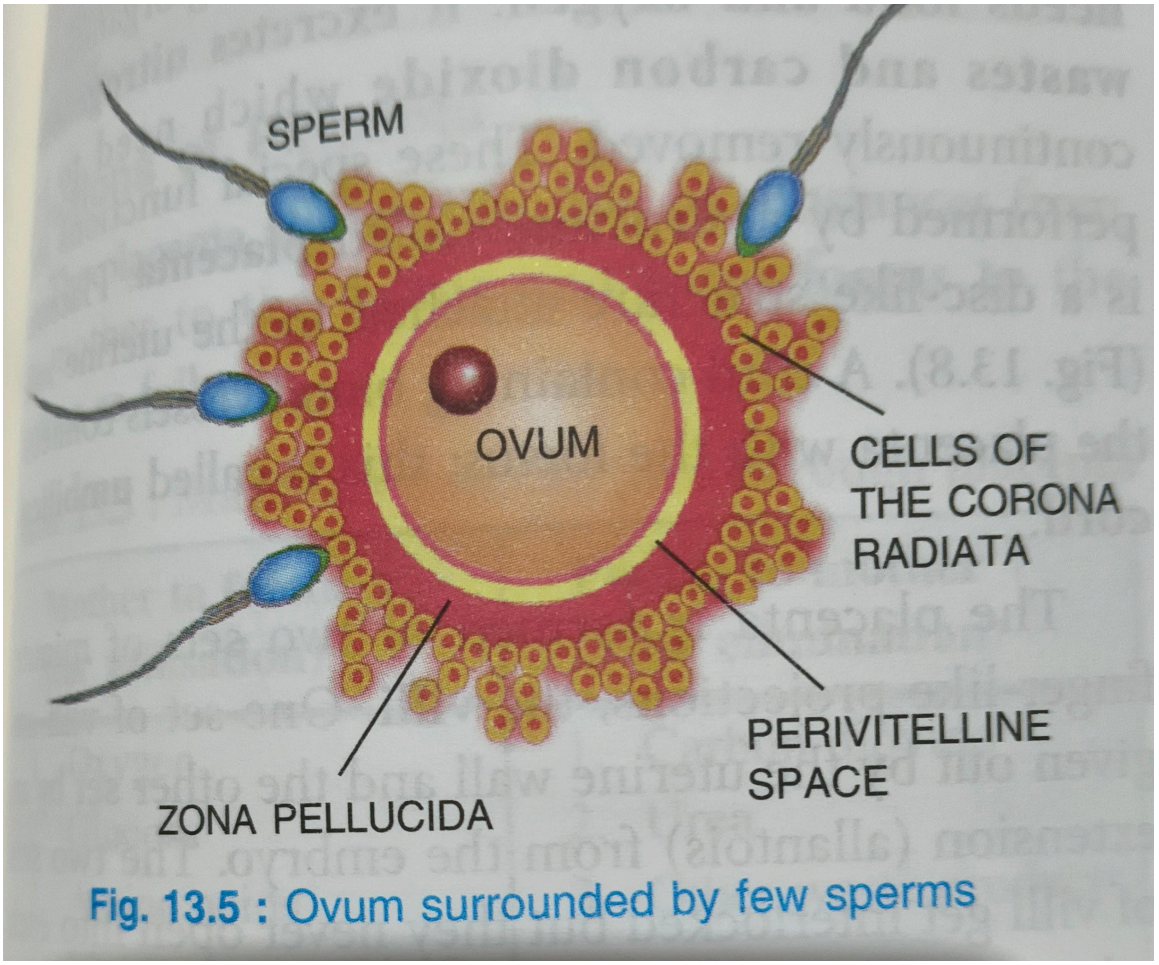
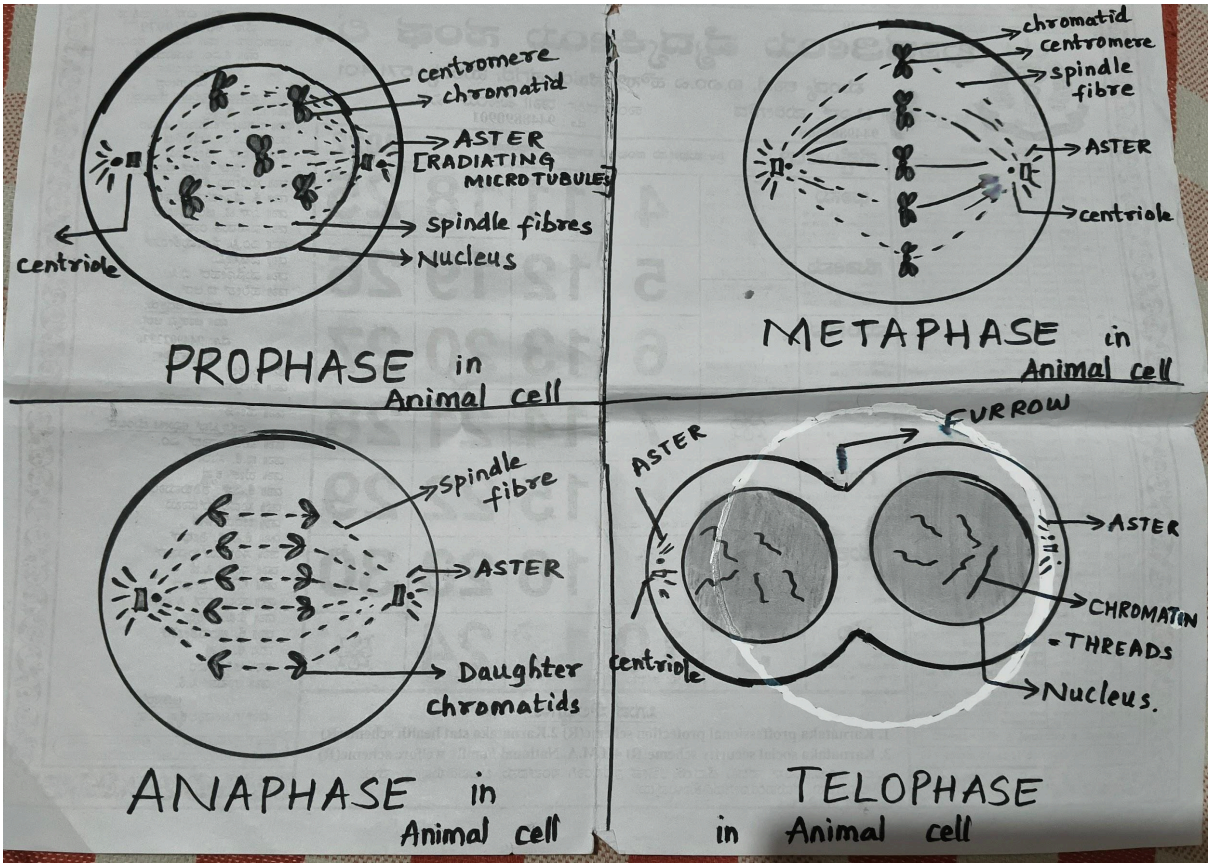
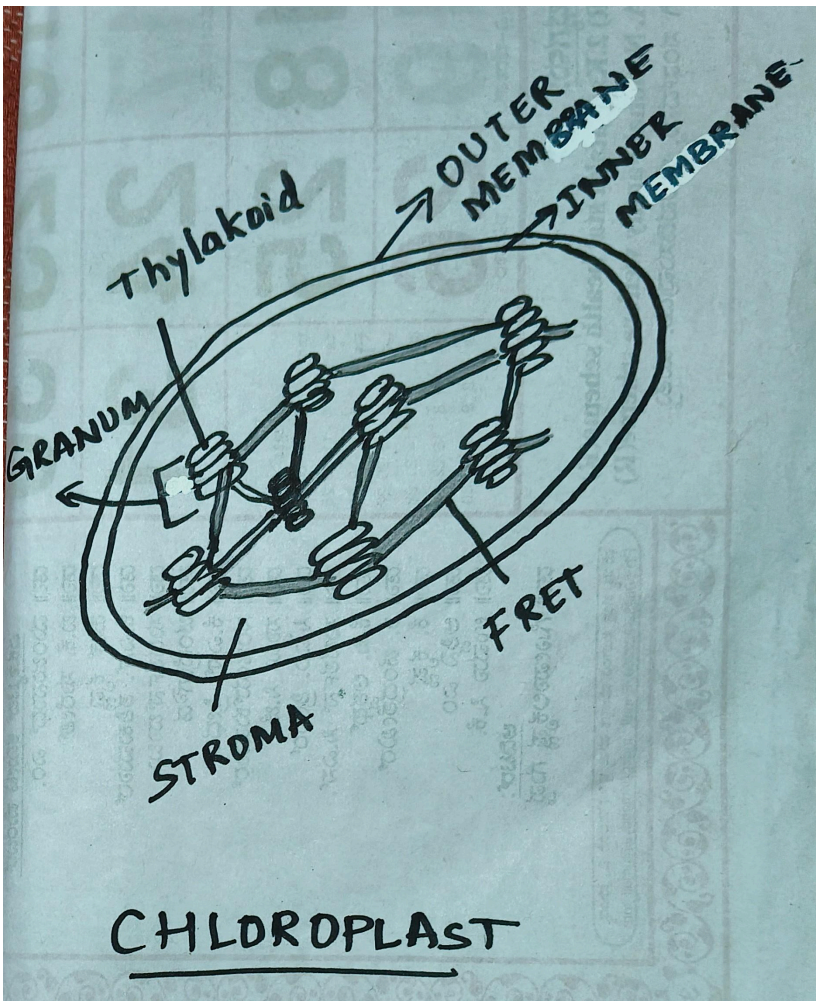
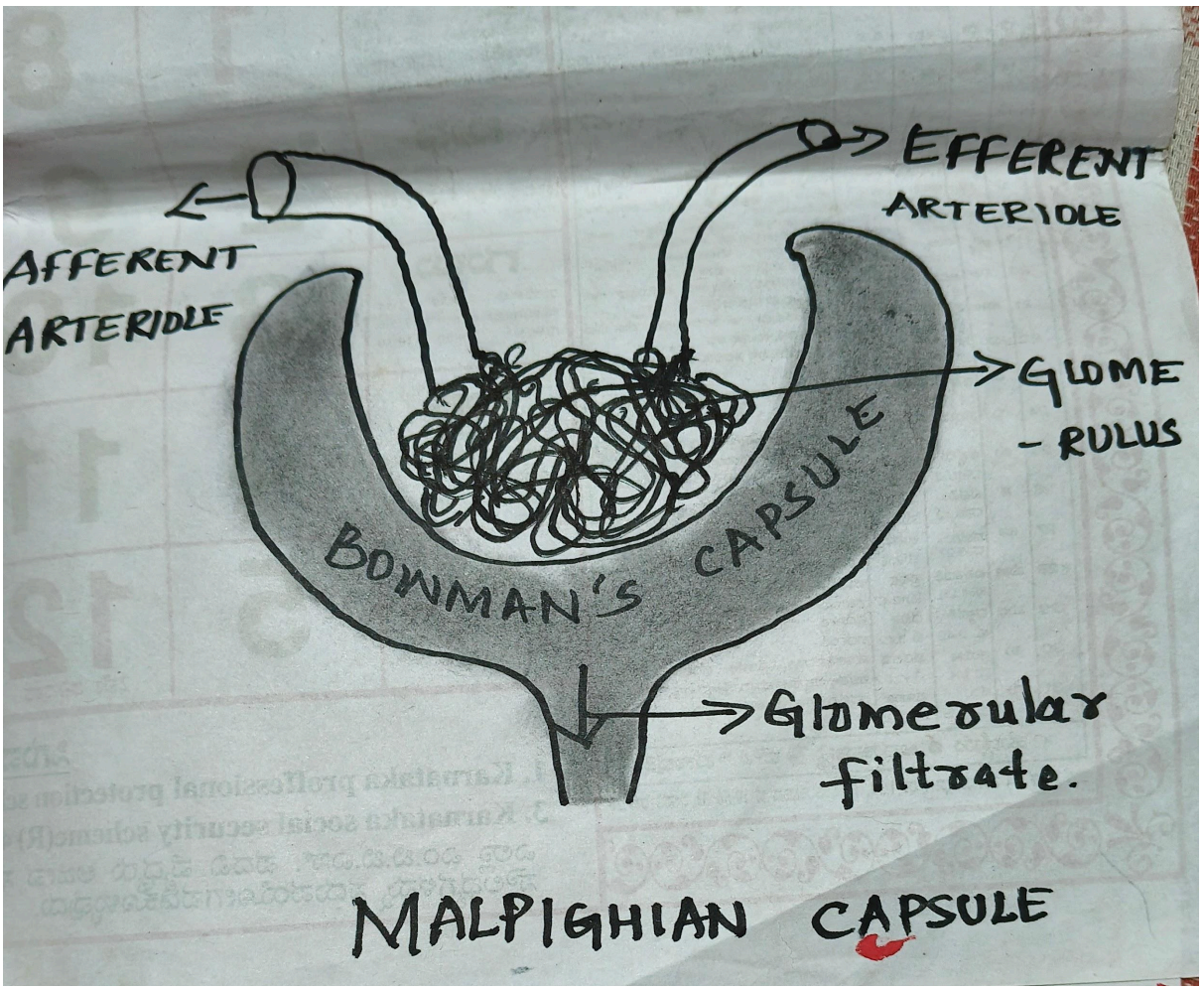


Fig. 13.5 : Ovum surrounded by few sperms

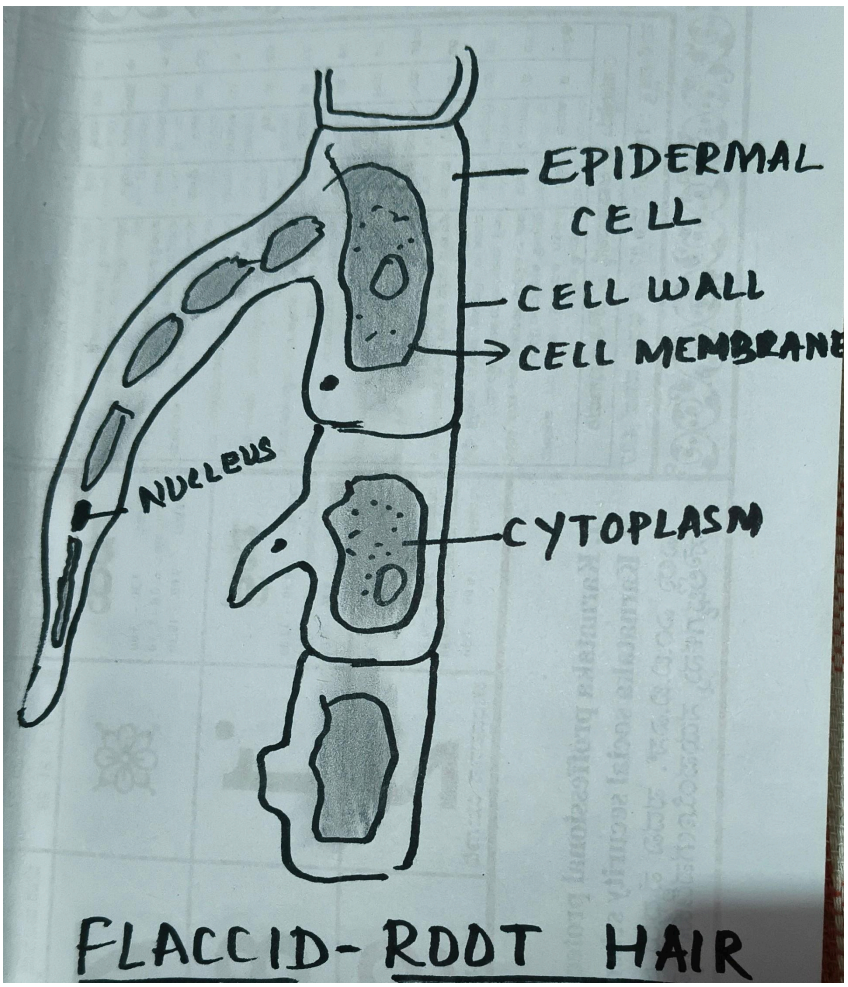




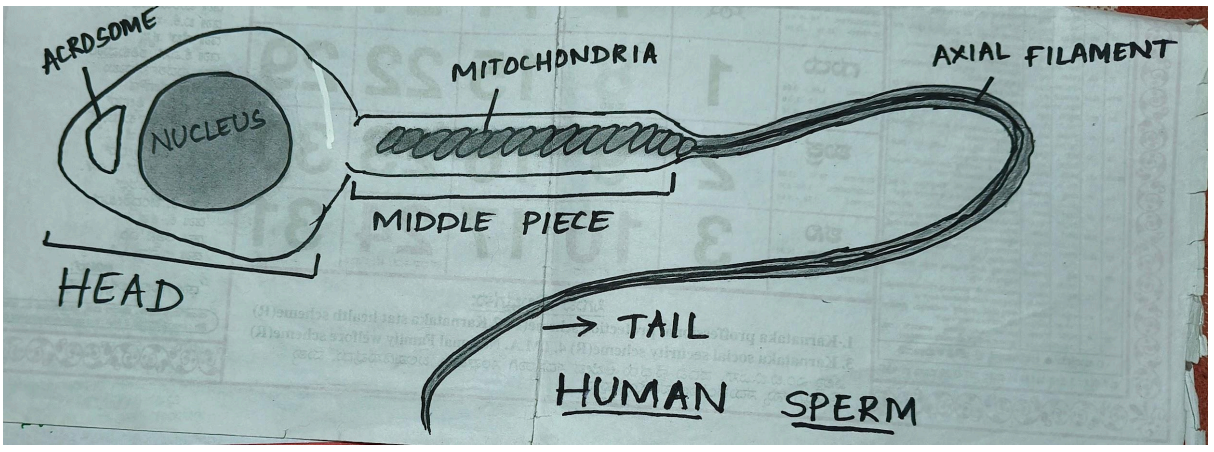
CHLOROPLAST



MALPIGHIAN CAPSULE



FLACCID- ROOT HAIR



HUMAN SPERM